

3D Macula Report

3D OCT-1(Ver.8.20)

Print Date : 2/5/2017



ID : 17-1560

Ethnicity : Asian

Technician :

Gender : Male

Fixation : OD(R) Macula

DOB : 5/9/1944

Age : 72 Scan : 3D(6.0 x 6.0mm - 512 x 128)

Name: B.LINGAPPA

OD(R)

Image Quality : **12** mode : Fine(2.0.0)
Capture Date : 2/5/2017



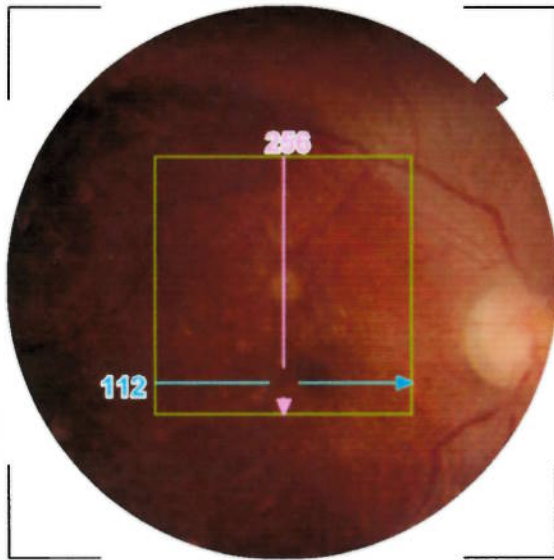

Retinal thickness map ILM - RPE / Red-free



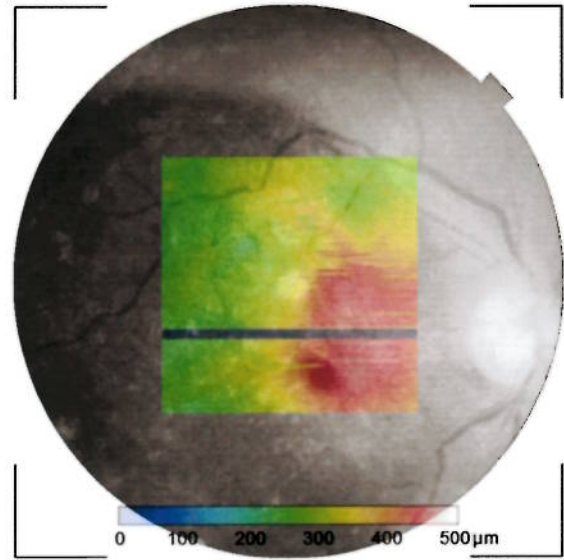

Retinal thickness ILM - RPE(μm)

ETDRS

Shadowgram

	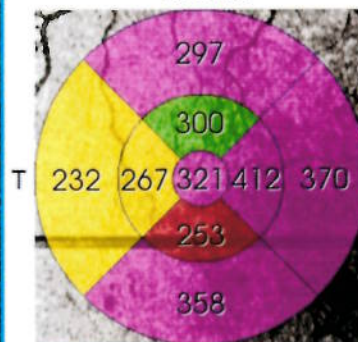 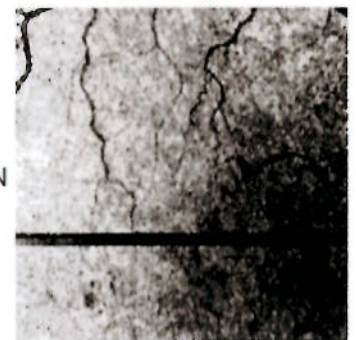 1	5	95	99 (%)	
Average Thickness					312.9
Center Thickness					314
Total Volume					8.84



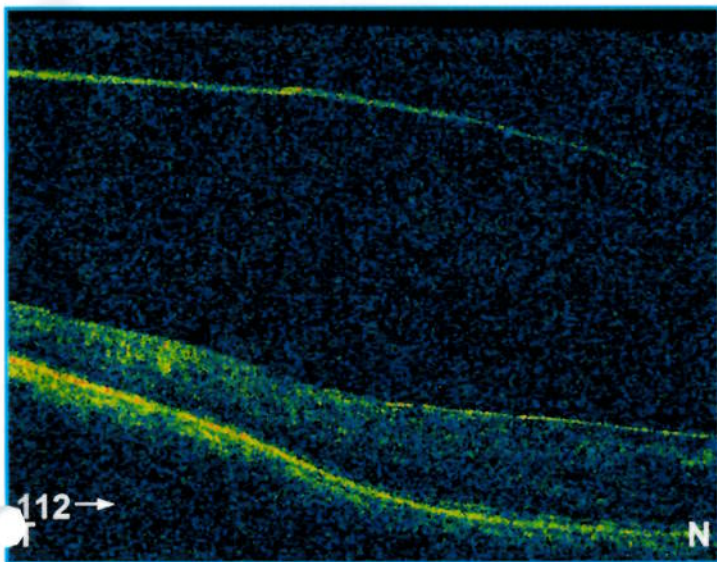

ILM - RPE Map

S



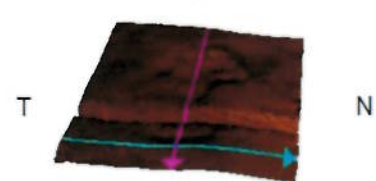

RPE Surface

S



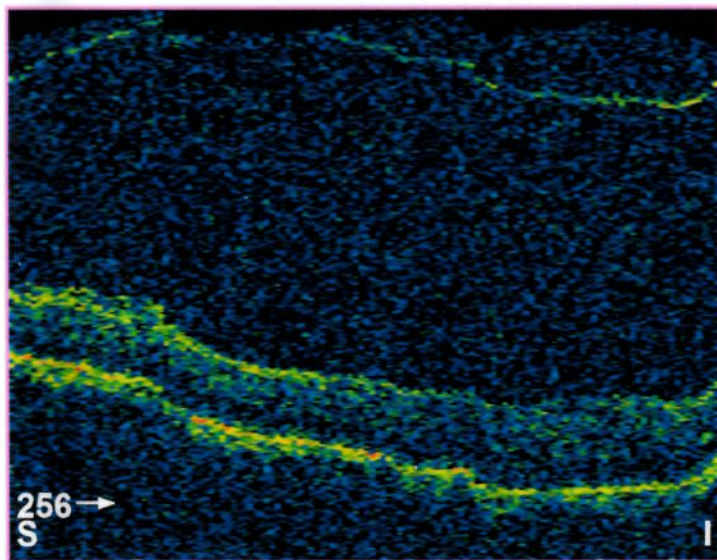

Comments :

PVD
ERM+

PR absent (foveal contour lost), RPE-ok.

Signature :

Date :